



Feeding Intolerance and Vomiting Caused by Duodenal Pancreatic Heterotopia in a Neonate

Duodenal Pankreas Heterotopisi Nedeniyle Beslenme İntoleransı ve Kusma Gelişen Bir Yenidoğan Olgusu

Betül Siyah Bilgin¹, Sevim Ünal¹, Deniz Gönülal¹, Ceyda Tuna Kırsaçlıoğlu²

¹Ankara Children's Hematology-Oncology Research Hospital, Clinic of Neonatology, Ankara, Turkey

²Ankara Children's Hematology-Oncology Research Hospital, Clinic of Pediatric Gastroenterology, Ankara, Turkey

ABSTRACT

Pancreatic heterotopia (PH) is a congenital abnormality defined by the presence of an ectopic pancreatic tissue outside the usual anatomic location of the pancreas. The frequency of the disorder is reported to be 0.2-15% in autopsies, 1-2% in laparotomies. The most common locations are the stomach, duodenum and jejunum. The symptoms develop as per the localization particularly in the elderly. We presented a term neonate with a birth weight of 4460 gr hospitalized due to bilious vomiting 10 days after birth. The neonate presented 17% of dehydration, jaundice, and hypochloremic alkalosis on admission. Upper gastrointestinal contrast study demonstrated delayed passage. A mass of lace appearance in the second part of the duodenum was observed by endoscopy and was surgically excised. The diagnosis of PH was made through histopathological analysis. We want to highlight that although relatively rare, PH should be considered in the differential diagnosis of neonates with vomiting and feeding intolerance. The mass must be excised, if the symptoms develop.

Keywords: Infant, newborn, vomiting, pancreatic heterotopia

ÖZ

Pankreas heterotopisi (PH) pankreasın anatomik konumu dışında ektopik yerleşimi olarak tanımlanan bir doğumsal anomalidir. Sıklığı otopsilerde %0,2-15, laparotomilerde %1-2 olarak bildirilmektedir. Mide, duodenum ve jejunum en sık bildirilen yerleşim bölgeleridir. Semptomlar özellikle ileri yaşlarda, lokalizasyon yerine göre değişmektedir. Burada safralı kusma nedeniyle 10 günlükken yenidoğan yoğunbakım ünitesine yatırılan, 4460 gr doğmuş term bir yenidoğan sunulmuştur. Hastaneye yatırıldığında doğum ağırlığına göre %17 kilo kaybı, sarılık ve hipokloremik alkalozu olan bebeğin, üst gastrointestinal kontrast çalışmasında intestinal pasajda gecikme saptandı. Hastanın endoskopik incelemesinde duodenumun ikinci kısmına yerleşmiş, dantel görünümlü bir kitle görüldü ve cerrahi tedavi uygulandı. Kitlenin histopatolojik değerlendirilmesiyle PH tanısı konuldu. Bu olgu nedeniyle safralı kusma ve beslenme intoleransı olan yenidoğanların ayırtıcı tanısında, nadir görülmekle birlikte PH'nin akılda bulundurulması gerektiği vurgulanmak istenmiştir. Semptomatik olgularda cerrahi tedavi uygulanmalıdır.

Anahtar Kelimeler: Bebek, yenidoğan, kusma, pankreatik heterotopi

Address for Correspondence/Yazışma Adresi

Betül Siyah Bilgin MD, Ankara Children's Hematology-Oncology Research Hospital, Clinic of Neonatology, Ankara, Turkey
Phone: +90 312 596 96 00 E-mail: betulsyah@yahoo.com

Received/Geliş tarihi: 27.04.2016 Accepted/Kabul tarihi: 13.06.2016

©Copyright 2016 by Galenos Yayınevi

The Journal of Pediatric Research published by Galenos Yayınevi.

Introduction

Pancreatic heterotopia (PH) is a congenital abnormality referring to an ectopic pancreatic tissue outside the usual anatomic location of the pancreas (1). The first case of PH was originally described as a pathological entity by Jean Schutz in 1727 in the ileal diverticulum, but it was not histologically demonstrated. PH is most commonly located in the stomach (26%), duodenum (28%) and jejunum (16%) and the lesion is generally of small size. Other locations are the gallbladder, liver, colon, appendix, omentum, Meckel's diverticulum, and ileum. These abnormalities are typically accidentally discovered during endoscopy, surgery, or autopsy, with an incidence of 1-2% in patients undergoing laparotomy, 0.2-15% in autopsies, and 0.2% in upper abdominal operations (2).

Most of the patients are completely asymptomatic and the lesion is rarely considered as a possible cause of clinical symptoms. Although it is usually asymptomatic, some patients with PH may develop clinical symptoms such as abdominal pain, gastrointestinal bleeding, dyspepsia, obstruction, and complications including intussusception, pancreatitis, pseudocyst formation, insulinoma and pancreatic cancer. Malignancy related to PH particularly occurs in the elderly. The condition is generally determined after the fourth decade and the treatment is surgical resection to prevent complications and eliminate the symptoms (3). Herein, we presented a neonate with PH as a rare cause of bilious vomiting in the neonatal period, because the condition rarely becomes symptomatic in newborns.

Case Report

A 10-day old boy, born to a healthy 31 year-old mother's fourth pregnancy at 41 weeks via vaginal delivery, was admitted to our hospital due to vomiting. The neonate weighed 4460 g at birth and was hospitalized for respiratory distress. Ampicillin, gentamicin and nasal continuous positive airway pressure were applied for 2 days. He was discharged on the fourth postnatal day; but bilious vomiting was observed with a gradual increase in amount and frequency. The parents stated that the baby had neither urinated nor passed stool for 2 days. On admission, physical examination revealed 17% of weight loss, abdominal distention, jaundiced skin up to knees, subconjunctival hemorrhage. Absence of movement and Moro reflex on the right arm was considered to be as a result of brachial plexus injury during labour.

On admission, laboratory analysis revealed hypochloremic alkalosis (serum chloride level 92 mmol/L, arterial blood gases; pH 7.56, partial pressure of carbon dioxide 36 mmHg, partial pressure of oxygen 76.3 mmHg, and bicarbonate 32.4 mmol/L) and indirect hyperbilirubinemia (total bilirubin 15.5 mg/L). Plain abdominal radiography and ultrasonography (USG) showed normal findings, and echocardiography demonstrated mild septal hypertrophy. He was administered enteral nutrition every 3h. However, this procedure was

stopped due to bilious vomiting and, parenteral nutrition was started. We also determined bilious drainage via nasogastric tube.

We ruled out ileus caused by sepsis or electrolyte-mineral abnormalities, adrenal insufficiency, and inborn errors of metabolism because the hemogram, acute phase reactants, biochemical analysis, ammonia, and metabolic screening were within the normal limits. As the plain abdominal radiography and USG revealed no abnormalities, we did not consider pyloric stenosis, intraabdominal mass or annular pancreas.

We evaluated the infant using upper gastrointestinal contrast study and observed normal findings except for delayed passage. We excluded pyloric stenosis, intestinal obstruction (intestinal atresia, malrotation, volvulus, web, mass, or other lesions), and gastroesophageal reflux disease as per the findings of the gastrointestinal USG and contrast study. We did not consider Hirschsprung disease because there was no history of delayed passage of the first meconium, constipation, abdominal distention, toxic megacolon, and failure to pass stool. Munchausen syndrome by proxy was ruled out according to the history. Intussusception was not considered as sausage-shaped abdominal mass and progressive symptoms were not observed.

Esophagogastroduodenoscopy revealed a mass of lace appearance in the second part of the duodenum, not completely obstructing the lumen. The mass did not allow the transition of the scope to the distal part and it was surgically excised (Figure 1). Histopathological examination demonstrated submucosal pancreatic tissue with pancreatic acini, ducts, and mixed non-islet cells (Figure 2). Enteral nutrition was administered to the infant 5 days after the operation, and feeding intolerance did not develop. The patient received full-enteral nutrition and achieved weight gain. He was discharged without vomiting on the 23rd day after birth.

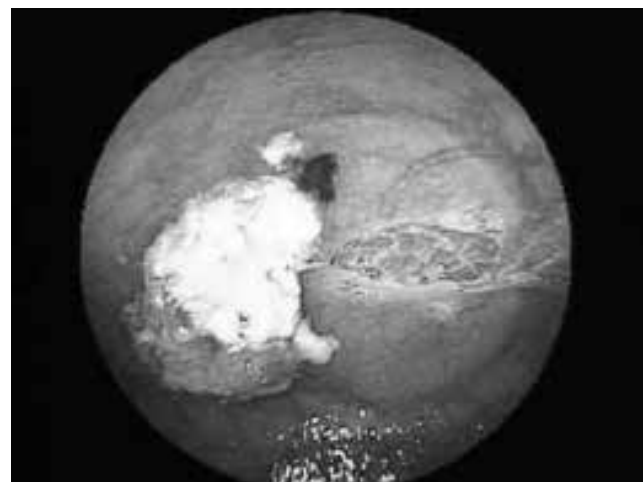


Figure 1. Endoscopic appearance of the duodenal heterotopic pancreas

Discussion

PH, defined by a pancreatic tissue outside the usual pancreatic location, most often becomes symptomatic in the elderly, but may manifest at any age including neonates (3). Because many patients are asymptomatic, the actual incidence of PH is unknown; it is rare in children and more prevalent among girls in childhood (4-7). Ogata et al. (6) reported a PH incidence of 0.44% in children, and 6 out of 12 patients were diagnosed in the neonatal period. We herein presented a case of PH in a male newborn, because this condition is rarely considered and diagnosed in the neonatal period, being commonly asymptomatic at this age. Our case with PH suffered bilious vomiting within the first week after birth.

The clinical symptoms of PH are non-specific, depending on the location and size of the lesion, besides the involvement of overlying mucosa. Autopsy series have demonstrated that heterotopic pancreatic tissue may enlarge with age and become symptomatic, and the initial symptom may be vomiting. Epigastric pain, tarry stool, abdominal fullness, dyspepsia, gastric ulcers, changes in bowel habit, obstructive jaundice, vomiting, weight loss, and gastrointestinal bleeding are reported in adults (3,4,6). Occasionally, it may cause invagination or intussusception (8,9). The heterotopic pancreatic tissue can undergo complications such as inflammation (acute-chronic pancreatitis, and abscess), obstruction (gastric outlet-jejunal obstruction), pseudocyst formation and malignant transformation (7). Rare manifestations and complications include hyperinsulinism and Zollinger-Ellison syndrome. Olguner et al. (10) reported a 12-year-old girl with a long-lasting history of sporadic bilious vomiting due to a 2x2 cm jejunal PH; they suggested that PH causes dysmotility and/or local spasm. We assume that our case with PH became symptomatic as bilious vomiting due to mass effect.

PH is most commonly located submucosally (75%) in the upper gastrointestinal tract; followed by stomach (25-38%), duodenum (17-36%), jejunum (15-21%), bowel diverticula (7.3%), and Meckel's diverticulum (5.3%) in adults. PH located

in the esophagus, gallbladder, ampulla of vater, common bile duct, choledochus, liver, spleen, lungs, omentum, colon, mediastinum, lymph nodes, urinary bladder, and fallopian tubes is rarely described. It may also be observed as an umbilical polypoid tissue (3,4). The lesion is commonly located in the stomach, duodenum and jejunum in neonates (3,6,7,11). In the reported case, PH was observed in the second part of the duodenum. There is no specific method for the diagnosis of PH, and preoperative diagnosis is difficult (3). Upper gastrointestinal contrast study and endoscopy are important for the definition of the lesion. Typical findings are filling defect and the appearance of central umbilication. Computed tomography reveals non-specific findings, and gastrointestinal endoscopy should determine small lesions not demonstrable by radiological examination. If there is no central umbilication, distinguishing PH from other lesions of similar appearance (i.e., leiomyoma, lymphoma, adenomatous polyp, stromal tumor, and polypoid form of gastric carcinoma) is difficult. Endoscopic biopsy may be difficult and a definite diagnosis is often made only by surgical excision. Capsule endoscopy and enteroscopy are new methods for detecting the lesion (12). Histological examination of the biopsy obtained by endoscopic ultrasound-guided fine needle aspiration has a sensitivity of 80-100% and is considered as the gold standard for diagnosis (12). In the reported case, upper gastrointestinal contrast study demonstrated delayed passage, while gastrointestinal endoscopy demonstrated a submucosal mass in the second part of the duodenum causing partial obstruction. The diagnosis was made by histopathological examination.

The pathogenesis of PH is not well-understood and several theories have been hypothesized; theories of misplacement and metaplasia are the most likely ones (13). Heinrich defined three types of PH in 1973 and four types were modified by Gaspar Fuentes et al. (14). Type I heterotopia consists of typical pancreatic tissue with acini, ducts, and islet cells similar to those observed in the normal pancreas. Type II heterotopia consists of pancreatic ducts only, referred to as canalicular type. Type III heterotopia is characterized by acinar tissue only (exocrine pancreas). Our case was considered as type II according to the classification by Gaspar Fuentes et al. (14).

In summary, PH is a rare and asymptomatic disorder in the neonatal period, turning its diagnosis into a challenge. It is usually located in the stomach, duodenum and jejunum in the neonatal period. Although relatively rare, PH should be considered in the differential diagnosis of neonates with vomiting and feeding intolerance due to mass effect. The mass must be excised, if the symptoms develop.

Ethics

Informed Consent: It was taken.

Peer-review: Externally and Internally peer-reviewed.

Authorship Contributions

Surgical and Medical Practices: Ceyda Tuna Kırsaçlıoğlu, Concept: Betül Siyah Bilgin, Sevim Ünal, Design: Betül Siyah Bilgin, Deniz Gönülal, Data Collection or Processing: Betül

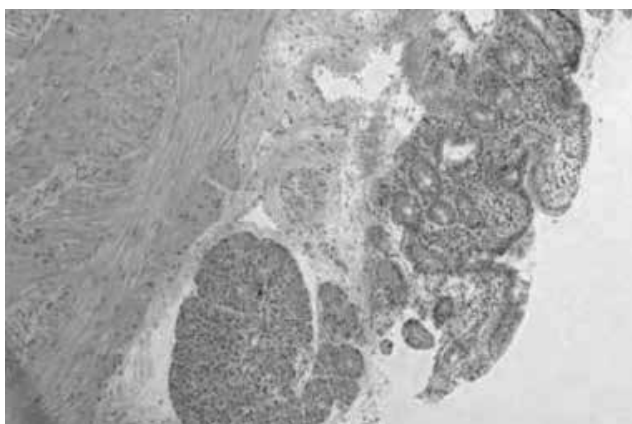


Figure 2. Histopathological appearance of the duodenal heterotopic pancreas

Siyah Bilgin, Analysis or Interpretation: Sevim Ünal, Literature Search: Deniz Gönülal, Writing: Betül Siyah Bilgin.

Conflict of Interest: No conflict of interest was declared by the authors.

Financial Disclosure: The authors declared that this study received no financial support.

References

1. De Castro Barbosa JJ, Dockerty MB, Waugh JM. Pancreatic heterotopia; review of the literature and report of 41 authenticated surgical cases, of which 25 were clinically significant. *Surg Gynecol Obstet* 1946;82:527-42.
2. Inoue Y, Hayashi M, Arisaka Y, Higuchi K, Egashira Y, Tanigawa N. Adenocarcinoma arising in a heterotopic pancreas (Heinrich type III): a case report. *J Med Case Rep* 2010;4:39.
3. Gupta MK, Karlitz JJ, Raines DL, Florman SS, Lopez FA. Clinical case of the month. Heterotopic pancreas. *J La State Med Soc* 2010;162:310-3.
4. Shetty A, Paramesh AS, Dwivedi AJ. Symptomatic ectopic pancreas. *Clin Rev* 2002;58:203-7.
5. Ormarsson OT, Gudmundsdottir I, Marvik R. Diagnosis and treatment of gastric heterotopic pancreas. *World J Surg* 2006;30:1682-9.
6. Ogata H, Oshio T, Ishibashi H, Takano S, Yagi M. Heterotopic pancreas in children: review of the literature and report of 12 cases. *Pediatr Surg Int* 2008;24:271-5.
7. Ueno S, Ishida H, Hayashi A, Kamagata S, Morikawa M. Heterotopic pancreas as a rare cause of gastrointestinal hemorrhage in the newborn: report of a case. *Surg Today* 1993;23:269-72.
8. Singh S, Batra A, Sangwaiya A, Marwah N, Rattan K, Sen R. Heterotopic pancreas presenting as ileoileal intussusception. *J Surg Case Rep* 2012;2012:13.
9. Tekin A, Aksoy F, Vatansev C, Kucukkartallar T, Belviranli M, Toy H. A rare cause of ileus: invagination due to ectopic pancreas. *Acta Chir Belg* 2008;108:343-5.
10. Olguner M, Ozdemir T, Ates O, Akgur FM, Aktug T, Ozer E. A case of proximal jejunal ectopic pancreas causing sporadic vomiting. *Turk J Pediatr* 2003;45:161-4.
11. Saka R, Gomi A, Sugiyama A, et al. Ectopic pancreas as a cause of jejunal obstruction in a neonate. *J Pediatr Surg* 2009;44:856-8.
12. Rocha HL, Bueno FK, Faraco J, et al. Heterotopic pancreas complicated by pseudocyst in the gastric wall diagnosed by endoscopic ultrasound-guided fine needle aspiration. *Endosc Ultrasound* 2013;2:159-61.
13. Trifan A, Tarcoveanu E, Danciu M, Hutanasu C, Cojocariu C, Stanciu C. Gastric heterotopic pancreas: an unusual case and review of the literature. *J Gastrointest Liver Dis* 2012;21:209-12.
14. Gaspar Fuentes A, Campos Tarrech JM, Fernandez Burgui JL, et al. [Pancreatic ectopias]. *Rev Esp Enferm Apar Dig* 1973;39:255-68.