

Primary gastric tuberculosis mimicking gastric cancer

Mide kanserini taklit eden primer mide tüberkülozu

İsmail Cem Eray¹, Ahmet Rencüzoğulları¹, Orçun Yalav¹, Kubilay Dalcı¹, Erdem Kakıl¹, Emine Bağır², Cem Kaan Parsak¹

ABSTRACT

A 42-year-old female patient with no previous known diseases who had complaints of postprandial epigastric pain and weight loss and who could not be diagnosed by endoscopic biopsy, although gastric cancer was suspected radiologically and endoscopically, was diagnosed with primary gastric tuberculosis by laparotomy and frozen section. Following anti-tuberculosis treatment, a complete clinical, radiological, and endoscopic response was achieved.

Keywords: Gastric, tuberculosis, cancer, PET-CT, laparotomy

ÖZET

Daha önceden herhangi bilinen bir hastalığı olmayan yemeklerden sonra epigastrik ağrı ve kilo kaybı şikayeti olan, radyolojik ve endoskopik olarak mide kanseri düşünülen ancak endoskopik biyopsi ile tanı konulamayan 42 yaşında kadın hastaya laparotomi ile primer mide tüberkülozu tanısı konuldu. Anti-tüberküloz tedavi sonrası klinik, radyolojik ve endoskopik tam yanıt elde edildi.

Anahtar Kelimeler: Mide, tüberküloz, kanser, PET-BT, laparotomi

INTRODUCTION

Gastric tuberculosis is a rare condition. Its symptoms vary depending on the location; however, gastric malignancy may be suspected first due to concomitant weight loss in cases without pulmonary involvement. For patients who cannot be diagnosed by endoscopic biopsy and when malignancy is suspected, positron emission tomography-computed tomography (PET-CT) may be an option if it does not originate from the mucosa. The aim of the present article is to report a case that was suspected to have gastric cancer but could not be diagnosed by repeated endoscopic biopsy, demonstrated very high involvement on PET-CT, and was diagnosed with gastric tuberculosis by laparotomy; a complete response was achieved after anti-tuberculosis treatment.

CASE PRESENTATION

Upper gastrointestinal endoscopy was applied to a 42-year-old female patient due to loss of appetite, postprandial epigastric pain, and weight loss. The endoscopy showed an ulcer extending into the greater curvature of the corpus, around 3 cm in diameter, with markedly elevated tissue, white exudates at the base of 8-9 mm in diameter at the center, highly depressed from the tissue and with indefinite margins that were considered to be of malignant nature. No malignancy was found from the biopsy conducted. The upper abdominal computed tomography (CT) revealed lymphadenopathy in the gastric cardia, with irregular wall thickening exceeding the serosa and with margins that could not be distinguished from the left adrenal gland. As a result of these examinations, PET-CT was performed on the patient, as malignancy was highly suspected, and revealed paratracheal, carinal, and subcarinal hypermetabolic lymph nodes, consistent with malignancy in the mediastinum. Maximum standardized uptake value (SUVmax: 14.6) and hypermetabolic soft tissue mass were consistent with malignancy in the area extending into the hepatogastric space (Figure 1). The patient was operated on due to the prediagnosis of gastric cancer. The surgical findings indicated a widely inflamed massive lesion in the gastric cardia, and the biopsy taken was sent for frozen section examination. During the biopsy, purulent discharge was drained from the mass, and the culture was sent for examination. Gastrotomy was not performed during the operation. When the result was reported as granulomatous disease (Figure 2), the operation was terminated. The pathology was reported as caseified granulomatous inflammation. The polymerase chain reaction (PCR) result was positive. The patient was administered anti-tuberculosis treatment and was closely monitored for possible perforation. After the treatment, a complete clinical, radiological, and endoscopic response was achieved (Figure 3 and 4).

DISCUSSION

The most common cause of gastrointestinal primary tuberculosis is food infected with tuberculous bacilli consumed orally. Secondary tuberculosis occurs when patients with active pulmonary tuberculosis swallow tuberculous bacilli (1-3). This acid-resistant microorganism most frequently locates in the

¹Department of General Surgery, Çukurova University Faculty of Medicine, Adana, Turkey

²Department of Pathology, Çukurova University Faculty of Medicine, Adana, Turkey

Address for Correspondence Yazışma Adresi

İsmail Cem Eray
Çukurova Üniversitesi Tıp
Fakültesi, Genel Cerrahi Anabilim
Dalı, Adana, Türkiye
Phone: +90 322 338 60 60
e-mail:
cem_era@yahoo.com

Received / Geliş Tarihi: 17.01.2014
Accepted / Kabul Tarihi: 09.03.2014

©Copyright 2015
by Turkish Surgical Association
Available online at
www.ulusalcerahidergisi.org

©Telif Hakkı 2015
Türk Cerrahi Derneği
Makale metnine
www.ulusalcerahidergisi.org
web sayfasından ulaşılabilir.

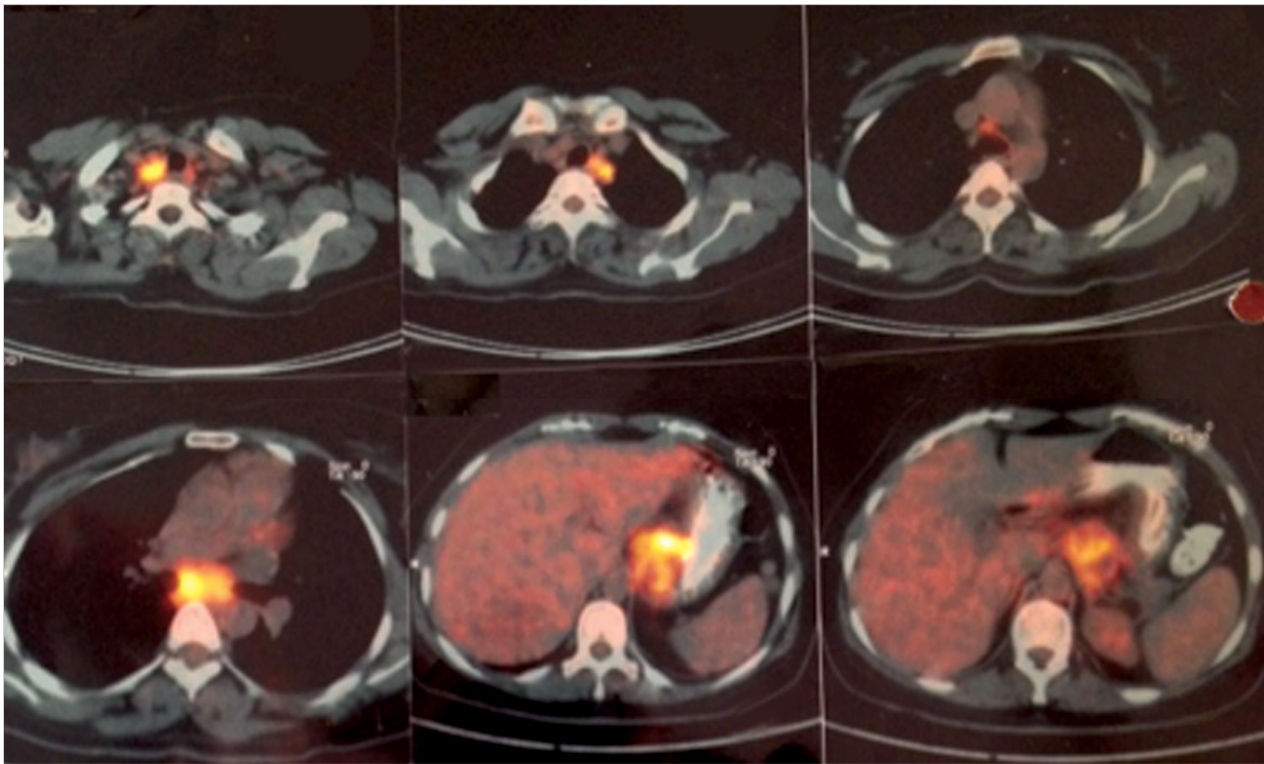


Figure 1. High ^{18}F -FDG uptake in the mediastinum and abdomen on PET/CT scan

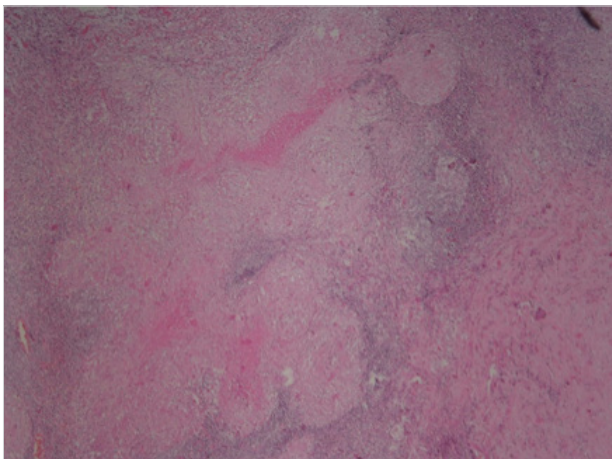


Figure 2. Caseified granulomatous inflammation (hematoxylin-eosin staining x200)

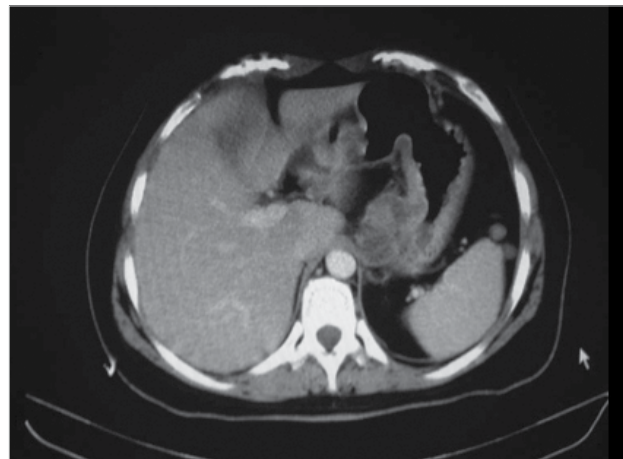


Figure 3. Computed tomography scan before anti-tuberculous treatment

ileocecal region, where there are plenty of lymphoid tissues. It is rarely found in the stomach. This may be due to the bactericidal effect of the stomach and the few lymphoid tissue in the stomach (4). This bacterium generally causes disease in the elderly when the immune system is impaired or in HIV patients when the immune system is severely affected. The most common involvement is in the antrum and prepyloric region, and it leads mostly to gastric outlet obstruction (3-8). Depending on the involvement of the lymph nodes, it may cause portal vein thrombosis and even some symptoms leading to portal hypertension (4).

Gastric lesions typically cause dyspeptic complaints, and generally, peptic ulcer is suspected. If the patient has lost weight, in addition to these complaints, gastric cancer should be considered first. Gastric cancer is diagnosed by biopsy. However,

diagnosis cannot always be made from the specimens taken by endoscopy. In such cases, tumors that do not originate from the mucosa, such as gastrointestinal stromal tumor (GIST) and lymphoma, should generally be considered. Some benign gastric diseases can mimic gastric cancer. If there are caseating granulomatous areas in the biopsy, gastric tuberculosis is considered. The diagnosis is made through the discovery of bacilli in the biopsy specimen. However, in some cases, when acid-resistant bacilli cannot be identified, PCR may aid in the diagnosis (9). After finding the deposition of fluorodeoxyglucose (^{18}F -FDG) in the tissues, PET-CT has an important role in staging the malignant disease and evaluating treatment. In addition to these indications, PET-CT is also used in cases where a diagnosis cannot be made and there is a strong clinical possibility of malignancy (10). However, ^{18}F -FDG also deposits in infections, inflammation areas, and autoimmune and granulo-

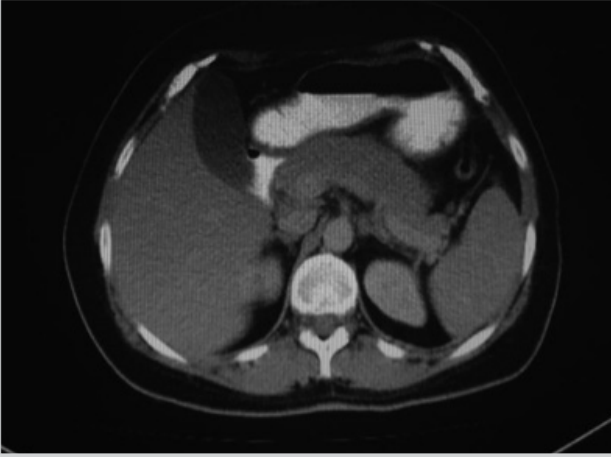


Figure 4. Computed tomography scan after anti-tuberculous treatment

matous diseases (11). Therefore, the diagnosis may shift more in favor of malignancy and accelerate the process to surgery.

CONCLUSION

In some patients who could not have a final diagnosis by endoscopic biopsy, the final diagnosis can be made by open biopsy. Frozen section examination may frequently be beneficial if it is a granulomatous disease. Therefore, frozen section examination may be a critical procedure prior to any radical intervention for patients who do not have a final diagnosis before operation. This is due to the fact that generally, full remission is observed after anti-tuberculosis treatment in patients suggestive of gastric tuberculosis following frozen section examination, and so, unnecessary procedures are avoided.

Informed Consent: After the patient was discharged we decided to present this case as a case report. So that we could not take a informed consent form from the patient.

Peer-review: Externally peer-reviewed.

Author Contributions: Concept - İ.C.E., E.K., E.B.; Design - A.R., O.Y.; Supervision - İ.C.E., C.K.P.; Data Collection and/or Processing - A.R., K.D., E.K., E.B.; Analysis and/or Interpretation - O.Y., K.D., C.K.P.; Literature Review - İ.C.E., E.K., A.R., E.B.; Writer - İ.C.E., C.K.P.; Critical Review - C.K.P., O.Y., K.D.

Conflict of Interest: No conflict of interest was declared by the authors.

Financial Disclosure: The authors declared that this study has received no financial support.

Hasta Onamı: Olgunun olgu sunumu olarak sunulmasına hasta taburcu olduktan sonra karar verilmiştir. Bu nedenle hastadan bilgilendirilmiş onam alınamamıştır.

Hakem değerlendirmesi: Dış bağımsız.

Yazar Katkıları: Fikir - İ.C.E., E.K., E.B.; Tasarım - A.R., O.Y.; Denetleme - İ.C.E., C.K.P.; Veri toplanması ve/veya işlemesi - A.R., K.D., E.K., E.B.; Analiz ve/veya yorum - O.Y., K.D., C.K.P.; Literatür taraması - İ.C.E., E.K., A.R., E.B.; Yazıyı yazan - İ.C.E., C.K.P.; Eleştirel inceleme - C.K.P., O.Y., K.D.

Çıkar Çatışması: Yazarlar çıkar çatışması bildirmemişlerdir.

Finansal Destek: Yazarlar bu çalışma için finansal destek almadıklarını beyan etmişlerdir.

REFERENCES

1. Zengin K, Taskin M, Cicek Y, Unal E, Ferahman M, Dogusoy G. Primary gastric tuberculosis mimicking gastric tumor that results in pyloric stenosis. *Eur Surg* 2003; 35: 220-221. [CrossRef]
2. Sönmez H. Primer mide tüberkülozu (olgu sunumu). *Sosyal Sigortalar Kurumu Tıp Bülteni* 1985; 4: 93-94.
3. Rasheed S, Zinicola R, Watson D, Bajwa A, McDonald PJ. Intra-abdominal and gastrointestinal tuberculosis. *Colorectal Disease* 2007; 9: 773-783. [CrossRef]
4. Amarapurkar DN, Patel ND, Amarapurkar AD. Primary gastric tuberculosis-report of 5 cases. *BMC Gastroenterology* 2003; 18: 6. [CrossRef]
5. Khan FY, AlAni A, Al-Rikabi A, Mizrakhshi A, Osman Mel-M. Primary gastric fundus tuberculosis in immunocompetent patient: a case report and literature review. *Braz J Infect Dis* 2008; 12: 453-455. [CrossRef]
6. Mukhopadhyay M, Rahaman QM, Mallick NR, Khan D, Roy S, Biswas N. Isolated gastric tuberculosis: a case report and review of literature. *Indian J Surg* 2010; 72: 412-413. [CrossRef]
7. Rao YG, Pande GK, Sahni P, Chattopadhyay TK. Gastroduodenal tuberculosis management guidelines, based on a large experience and a review of the literature. *Can J Surg* 2004; 47: 364-368.
8. Flores HB, Zano F, Ang EL, Estanislao N. Duodenal tuberculosis presenting as gastric outlet obstruction: A case report. *World J Gastrointest Endosc* 2011; 3: 16-19. [CrossRef]
9. Ecka RS, Wani ZA, Sharma M. Gastric tuberculosis with outlet obstruction: a case report presenting with a mass lesion. *Case Rep Med* 2013; 2013: 169051.
10. Boellaard R, O'Doherty MJ, Weber WA, Mottaghy FM, Lonsdale MN, Stroobants SG, et al. FDG PET and PET/CT: EANM procedure guidelines for tumour PET imaging: version 1.0. *Eur J Nucl Med Mol Imaging* 2010; 37: 181-200. [CrossRef]
11. Meller J, Sahlmann CO, Scheel AK. 18F-FDG PET and PET/CT in fever of unknown origin. *J Nucl Med* 2007; 48: 35-45.